

Superficial Hindlimb

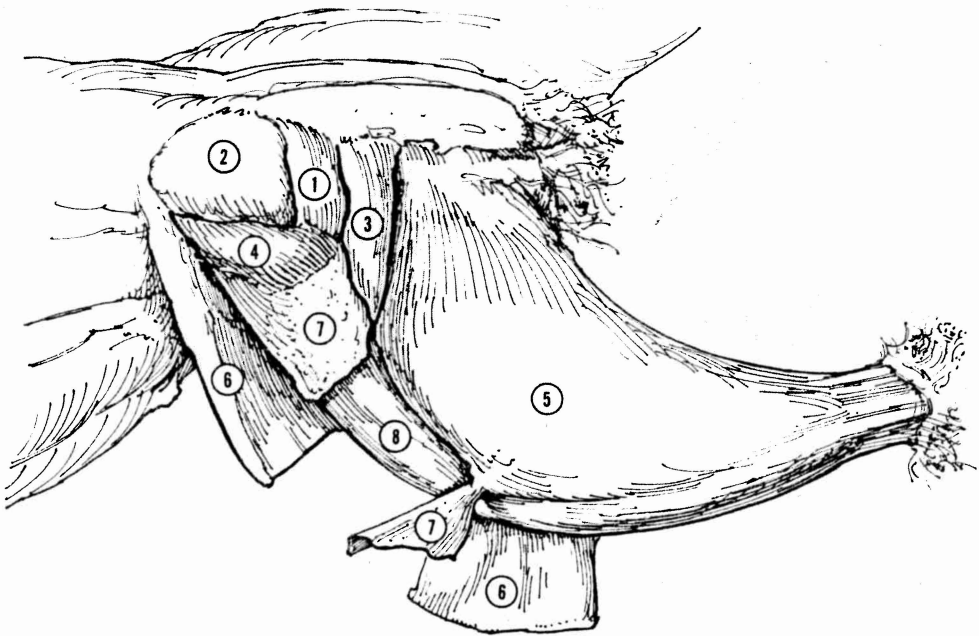

Figure 17-3b Superficial thigh muscles and hip muscles, lateral view.

1. Gluteus maximus (GLOO-tē-us MAX-i-mus)
2. Gluteus medius (GLOO-tē-us MĒ-dē-us)
3. Caudofemoralis (kaw'-dō-fem'-or-AL-is)
4. Tensor fasciae latae
5. Biceps femoris (Bĭ-seps FĒM-or-is)
6. Sartorius
7. Fascia lata (transected to expose vastus lateralis)
8. Vastus lateralis

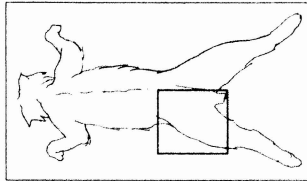

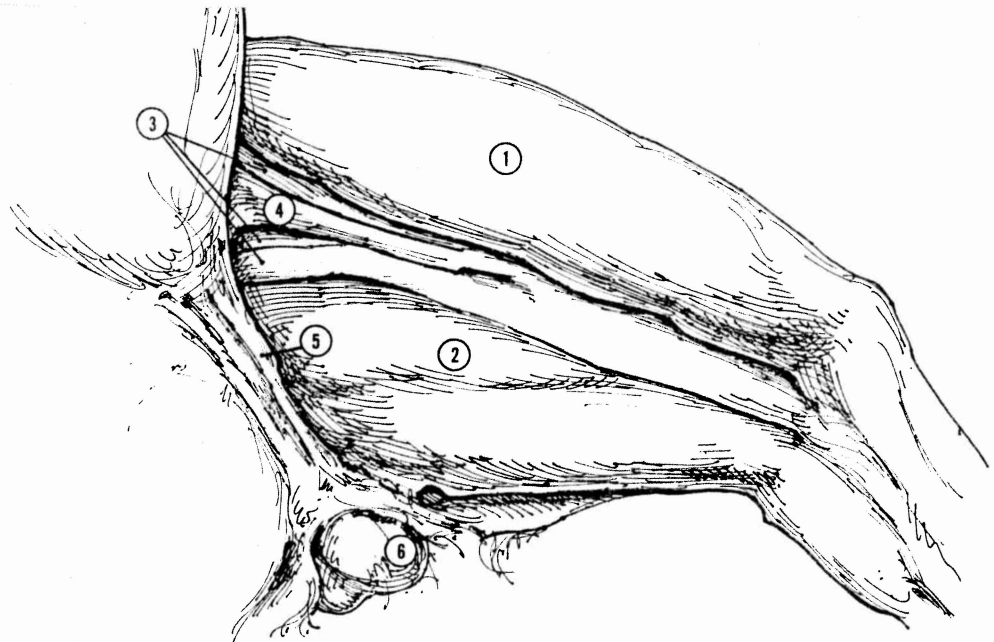

Figure 17-1b Superficial thigh muscles, medial surface.

1. Sartorius (sar-TOR-ē-us)
2. Gracilis (gra-SIL-is)
3. Adductor muscles (femoral triangle)
4. Blood vessels (femoral triangle)
5. Spermatic cord
6. Scrotum

